Non-Invasive Vascular Tests: A Must-Know for **Every CLT**

Jan Weiss, DHS, CLT-LANA CoxHealth OP Rehab Springfield, MO

May 4, 2019

How many of you receive generic "evaluate and treat lymphedema (edema) orders?"

How many of you question the etiology of the edema?

How many of you question the safety of performing CDT?

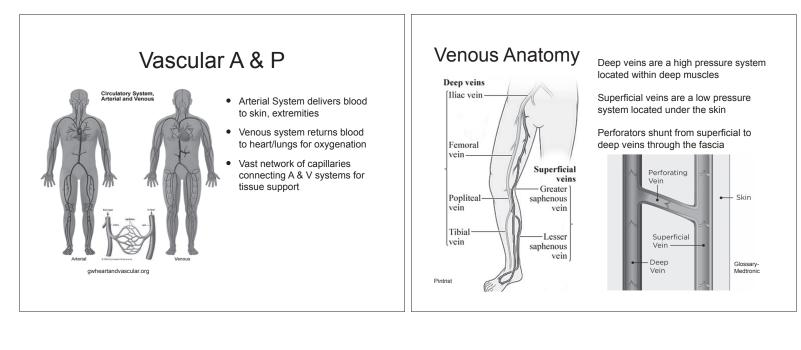

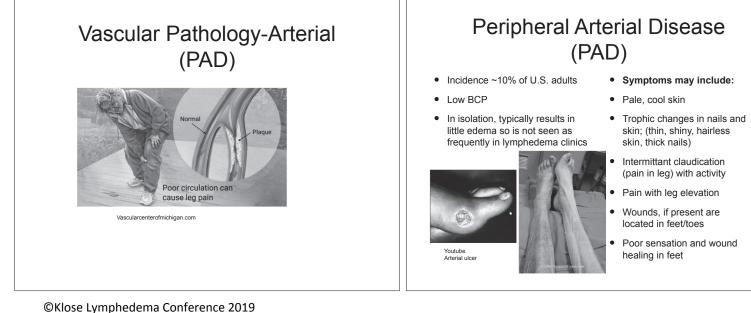

Vascular Pathology-Venous (CVI) Healthy Vein Valve Diseased Vein Valve

dynamiclegs.com

Chronic Venous Insufficiency (CVI)

- Incidence- ~40% of U.S. adults
- High BCP
- Typically results in extensive edema; seen very frequently in lymph clinics

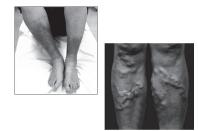

- Symptoms may include:
- Orthostatic edema
- May develop secondary phlebolymphedema due to damage of pre- and subfascial lymphatics
- "Phlebarthrosis"
- Progressive hemosiderin staining and lipodermatosclerosis in the distal leg (gaiter area)
- c/o leg aching, heaviness, itching, generalized fatigue
- Varicosities, spider, and reticular veins common
- Wounds, if present typically along medial side of leg

Differentiating between CVI and lymphedema

• Lymphedema and CVI both result in edema but from entirely different etiologies. Look at the differences. In contrast to CVI, the skin in cases of lymphedema maintains elasticity far longer than that with CVI.

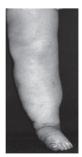

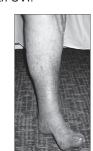

CVI and Lymphedema commonly coexist!

Phlebolymphedema is among the MOST common forms of lymphedema in the western world!!!

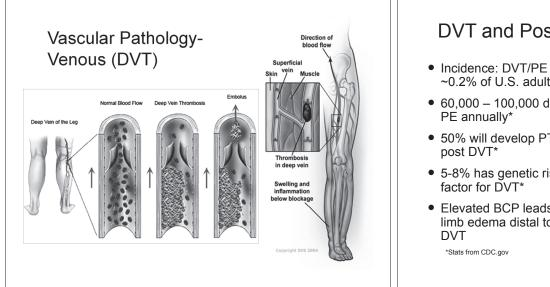

DVT and Post-thrombotic syndrome

- ~0.2% of U.S. adults*
- 60,000 100,000 die of
- 50% will develop PTS
- 5-8% has genetic risk
- · Elevated BCP leads to limb edema distal to

- Symptoms MAY include:
- Usually has a distinct and rapid onset
- Often related to triggering event
- . Limb may be slightly dusky colored and edematous distal to the DVT
- Pain may/may not be present
- Post-thrombotic sx are similar to CVI sx

Take Home Message

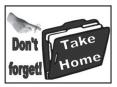

- There exist potentially limb and lifethreatening conditions that can develop within the vascular system!!
- It is essential for proper medical management, that you are aware of any vascular insufficiency or impairment

Mechanism for Evaluation and Management

- Review medical hx and risk factors
- Signs & Symptoms
- Special tests
- Recommendation for or against PT/OT treatment
 - POC
 - Medical referral

3 cases in which the "edema" etiology was uncertain LE edema of unknown origin- the importance of vascular screening: Case Study #1

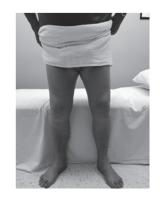

- What do you see?
- What information do you need to determine the cause of the edema?

Medical Hx and Risk Factors

- 63 yr male referred to lymph clinic with recent onset of BLE edema (3 mo on RLE, 7 weeks on LLE).
- Dx: Stage IV colon cancer; BLE edema. Currently in remission but still on chemo
- Multiple co-morbidities: NOT indicated in referral COPD, DM, HTN, DDD lumbar spine, obesity, OA, L THA, depression, PAD, CVI, recently closed chronic L heel ulcer
- Pt had undergone arthrectomies on BLE arterial systems in past 2 months, but no mention of that in the referral

Signs/Sx

- 227#; 5'11"; BMI 31.7; obese
- Moderate BLE edema feet to knees, RLE > LLE; moderately indurated and pitting
- Moderate soft, pitting feet edema
- Mild but non-pitting knee/thigh edema; no pelvic or genital edema
- Skin on lower legs, light red/warm
- A left heel ulcer is entirely closed
- Pt c/o the LE edema affecting his mobility and endurance
- · Leg pain with activity prior to vascular surgeries

Treatment considerations

- This patient has considerable BLE lymphedema needing treatment including compression
- Hx of severe PAD creating a heel ulcer, and leg pain with activity.
- He recently underwent revascularization, but does he have sufficient arterial supply to permit compression?

Vascular Special Tests Available on video

- Capillary Refill test
 - Measure of surface blood flow following brief pressure on end of toe
- Rubor of Dependency
 - Measure of ischemia (color change) in response to positional change
- Venous Filling time
 - Vascular test of arterial and venous sufficiency. Measure of speed of vein refill in response to positional change
- Ankle Brachial Index (ABI)- Doppler unit & B/P cuff
 Comparison of systolic B/P in arm with that of leg to determine adequacy of circulation to foot. Normal 1-1.2; mild-mod insufficiency .5- 1; severe <.5; >1.3 unreliable

Treatment considerations: What do you do?

- Information obtained from the medical chart should be a red flag during your evaluation and you should NOT proceed with treatment until obtaining clarification on his vascular status
- The following were performed:
 - Feet pulses not palpable due to edema
 - Skin on feet was pink, warm
 - Normal capillary refill (3 sec)
 - Rubor of dependency was unremarkable for signs of severe AI
 - ABI: RLE 1.08, LLE .92
 - OR refer to vascular MD if no Doppler
 - Sensory testing revealed good protective sensation in feet

Differential Diagnosis and Treatment

- •What is the most likely cause of the edema?
- What are potential contraindications/red flags?
- Is this patient appropriate to treat with conservative measures?

Plan of Care

- Based upon the encouraging findings from testing: CDT was initiated including skin care and compression bandaging from feet to knees
- Instructed in remedial LE exercise
- Pt educated in pain and circulatory precautions
- Pt scheduled to return the next day
- Set up for CDT treatment 3-5x/wk for 4 weeks to include fitting with compression garments for BLE.

Take Home Message

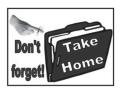

 Secondary lymphedema, regardless of etiology may be mixed PAD. Without proper evaluation and vascular testing, treatment with compression could have been detrimental!! LE edema of unknown origin- the importance of vascular screening: Case Study #2

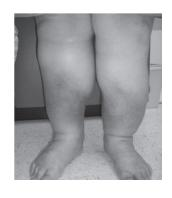

- What do you see?
- What information do you need to determine the cause of the edema?

Medical Hx and Risk Factors

- 50 yr male with long hx of BLE edema; referred to lymphedema clinic with diagnosis of "BLE lymphedema"
- Venous studies have ruled out DVT, but he has significant venous reflux
- No surgical history
- He reports the swelling would worsen during the day, and reduce at night for several years
- · Currently the edema persists day and night
- He was fit with OTC compression stockings 2 yrs ago, but stopped wearing them when they creased in to the skin at the ankle and knee causing pain

Signs/Sx

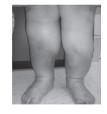

- BMI 42
- Edema present in B legs and feet
- Pitting edema noted in feet; distal legs are fibrotic with little pitting possible; mild soft edema present in proximal legs and knees
- Legs have hemosiderin staining in distal legs

Special Tests

- · Foot pulses were not palpable due to edema
- Skin on feet was warm, pink
- Normal capillary refill (<3 sec)
- Nothing in medical hx indicated risk of PAD, and sx were not consistent with PAD, so ABI and Rubor of Dependency tests were not performed

Differential dx & treatment

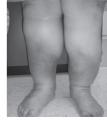

- What is the most likely cause of the edema?
- Is this patient appropriate to treat?
- Contraindications/red flags
- Compression garment recommendations

Ambulatory Venous Pressure

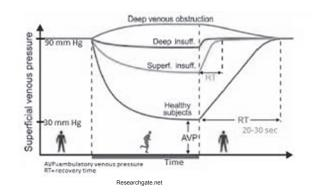

Benefits of compression garments during ambulation

- Decreases venous reflux and v. hypertension ^{1,2}
- Decreases ambulatory venous pressure
- Improved venous flow promotes release of beneficial vasoactive mediators ^{1,2}
- Reduces blood volume in legs due to reduction in vein diameter; enhances blood volume return to the heart^{1,2}
- Improves efficiency of calf ms pump ³
- Stimulates lymphatics for improved drainage ^{1,2,3}
- Opposes fluid filtration 1,2,3

Why do 30-40 mm Hg stockings help venous return from the legs when standing pressures are ~100 mm Hg?

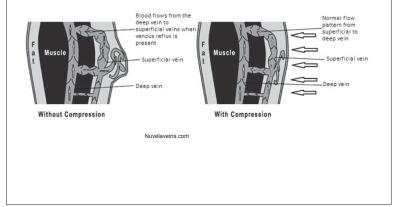

Plan of Care

- Based upon the positive findings from testing: CDT was initiated including skin care and compression bandaging from feet to knees
- Education included: remedial LE exercise, walking program, weight control, LE elevation when at rest
- Set up for CDT treatment 3-5x/wk for 4 weeks to include fitting with ~30-40 mm Hg compression garments for BLE.

Combined PAD and CVI

- ~10 % of US adults have AI
- ~40% of US adults have CVI
- ~30 % of those with CVI, also have some degree of AI. How might you know about these patients?

Medical history and risk factors

PAD

- Hx of CVD (MI, CVA, angina, stents)
- Smoker
- Hypertension
- Hyperlipidemia
- Obesity
- Diabetes

- CVI
- Hx: Deep venous thrombosis (DVT)
- Clotting disorders
- Lower extremity trauma
- Prolonged inactivity or standing
- Pregnancy
- Obesity
- Family history of venous disease (varicose veins)
- Age > 50 years

Signs/Sx: Comparison of Arterial and Venous Disease

	ARTERIAL INSUFFICIENCY	VENOUS INSUFFICIENCY	
Pain	Intermittent claudication; may progress to rest pain	Chronic, dull pain; progressive throughout the day	
Color	Pale to dependent rubor; a dull-to-bright reddish color; more common with advanced disease	Normal to cyanotic; more common with advanced disease	
Skin Temperature	Piokilothermic (taking on the environmental temperature); much cooler than normal body temp	Usually no effect on temperature	
Pulses	Diminished to absent without Doppler stethoscope	Usually normal; may be difficult to palpate; secondary to significant edema	
Edema	Usually not present unless combined disease or can be related to cardiac disease and congestive heart failure	Present: from mild to severe pitting edema; can have weeping edema fluid from open wounds	
Tissue Changes	Thin and shiny; hair loss; trophic changes the nails; muscle wasting	Stasis dermatitis with flaky, dry, and scaling skin; hemosiderin deposits (brownish discoloration); fibrosis with narrowing of the lower legs ("bottle legs")	
Wounds	Distal ulceration, especially on toes and inbetween in the web spaces; may develop gangrene and severe tissue loss	Shallow ulcers in the gaiter distribution of the foot and ankle; usually the medial surface	

Sussman C. 2012. Wound Care, 4th ed. A Collaborative Practice Manual for Physical Therapists and Nurses

Recommended guidelines for compression in presence of AI

- In patients with mixed ulceration, an ankle-brachial pressure index >0.5 and an absolute ankle pressure of >60 mm Hg, inelastic compression of up to 40 mm Hg does not impede arterial perfusion but may lead to a normalization of the highly reduced venous pumping function. ⁴
- This recommendation would also apply to patients with AI, without ulceration

How does compression help improve arterial flow?*

- Reduces arteriovenous pressure gradient, especially when combined with walking ¹
- Increases intravascular flow, sheer, and compressive strain in the venular endotheimum causing release of vasoactive mediators ^{2,5}
- Assists in removal of edema, relieving congestion around capillary beds, improving exchange of oxygen, nutrients
- *When ABPI is >0.4

Take home message

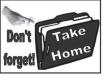

- Compression is the treatment standard of care for CVI
- Many patients with CVI will also have PAD
- It may be safe to fit your patients with combined CVI/PAD, compression stockings (with vascular testing and MD clearance)
- Patients must adhere to other health-related activities: exercise and walking, smoking cessation, weight control

LE edema of unknown origin- the importance of vascular screening: Case Study #3

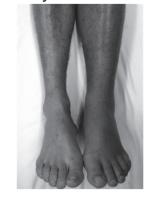

- •What do you see?
- •What information do you need to determine the cause of the edema and the proper treatment protocol?

Medical Hx and Risk Factors

- 40 yr male undergoing rehab S/P ACL repair
- Now 3 weeks PO. Pain is minimal; mild pitting edema present in the knee and lower leg to the ankle
- He has attended 5 OP treatment sessions, progressing well
- He arrives for his 6th visit, and the leg appears different and the patient voices concern

Signs/Sx

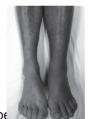

- He arrives for his 6th visit, and the leg app∈ shiny, slightly dusky colored and there is an increase in visible edema.
- The patient reports minimal discomfort other than tightness in the leg
- You measure the circumference of the limb, finding it measures 3 cm greater in affected leg

Deep Venous Thrombosis (DVT): Risk factors

- STRONG FACTORS
- Fracture (pelvis, femur, tibia)
- Hip/knee replacement
- Major general surgery
- Major trauma (esp. with venous damage)
- Spinal cord injury
- WEAKER FACTORS
- Prolonged immobility
- Obesity, aging, smoking

- MODERATE FACTORS
- Cancer/chemotherapy/Tamoxifen
- CHF or respiratory failure
- Oral contraceptive or HRT
- Prior DVT
- CVA
- Pregnancy/postpartum
- ADDITIONAL FACTORS
- Air travel, varicose veins, IV injections, sclerosing agents,
- Hypercoagulation, hereditary thrombotic disorders (Factor V Leiden), and Buerger's disease.

DVT: Signs/Symptoms

- The clinical indication of DVT can be difficult due to its various presentations. Some DVT cause distinct pain/tenderness, swelling, and discoloration in the limb; where others are relatively asymptomatic. Absence of pain does NOT R/O DVT!!
- Anytime your patient presents with recent or sudden onset of otherwise unexplained change in the limb, testing for DVT is warranted!!
- Homan's sign is no longer considered reliable; sensitivity of < 50%

Well's Clinical Decision Rule (For LE DVT)

Clinical Feature			
Active cancer (treatment ongoing, within 6 months, or palliative)			
Paralysis, paresis or recent plaster immobilisation of the lower extremities			
Recently bedridden for 3 days or more or major surgery within 12 weeks requiring general or regional anaesthesia			
Localised tenderness along the distribution of the deep venous system			
Entire leg swollen			
Calf swelling at least 3 cm larger than asymptomatic side			
Pitting oedema confined to the symptomatic leg			
Collateral superficial veins (non-varicose)			
Previously documented DVT			
Alternative diagnosis at least as likely as DVT*		-2	
Clinical probability simplified score			
VVT 'likely' 2 points		or more	
DVT 'unlikely'	Less than 2 points		

DVT case and Wells score

- 1 point- recent immobilization of LE
- 1 point recent LE surgery
- 1 point calf swelling of 3 cm
- 1 point pitting edema of symptomatic leg
- · NO alternative diagnosis to explain symptoms
- Total score = 4
- Decision is "DVT is likely" due to ≥ 2
- · Even when "unlikely" but still have concern, contact MD

DVT: Treatment Differential Diagnosis and Treatment • DVT is emergency due to the risk of pulmonary embolism. • anti-coagulant medication (blood thinner). In severe or recurrent cases, a filter (e.g. Greenfield filter) may be inserted What is the most likely into the inferior vena cava in an effort to prevent emboli from reaching the lunas. cause of the edema? • Compression therapy: indicted in acute stage to reduce the risk of What are potential DVT becoming an embolism. Subacute stage, compression is indicated to prevent chronic swelling (post-thrombotic syndrome) and the contraindications/red flags? formation of a new DVT. Is this patient appropriate to • MLD: Lacking scientific research that establishes MLD protocols for treat? patients with DVT, therapists generally observe the following clinical recommendations • No MLD should be performed for: 4-6 weeks if DVT present in lower leg; 4-8 weeks if DVT in thigh; 8-12 • weeks if in pelvic veins; lifetime on abdomen after pelvic DVT

Plan of Care

- Based upon the likelihood of DVT from the Wells Clinical Prediction Rule, the patient was NOT treated in rehab; MD was contacted ASAP
- Venous Doppler study confirmed LE DVT
- Pt was started on anti-coagulation and fit with OTC compression stocking, 30-40 mm Hg
- PT rehab was resumed soon after

DVT Special Tests/Diagnosis

 DVT is typically diagnosed by venous Doppler exam performed in supine position. This differs from the venous Doppler performed with pt standing for diagnosis of CVI

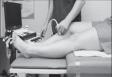

 DVT may also be diagnosed or confirmed with a D-dimer blood test which tests for fibrin in the blood

Take Home Message

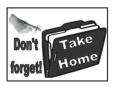

• You WILL encounter patients in your practice who have undiagnosed DVTs. You may be the first one to identify them and bring to attention of MD. You just MAY save a life!!

Thanks for your time and attention



References

 Best Practice for the Management of Lymphoedema, 2nd Ed. Compression Therapy; A Position Document on Compression Bandaging. International Lymphoedema Framework.
 Indications for Compression Therapy in Venous and Lymphatic Disease. Consensus Based on Experimental Data and Scientific Evidence Under the Auspices of the IUP. Int Angiology. 2008;27:193-219.

 Template for Practice. Compression Hosiery in Lymphoedema. Lymphoedema Framework. 2006.

 Compression therapy in mixed ulcers increases venous output and arterial perfusion. Mosti G., labichella ML, Partsch H. J Vascular Surg. 2012;55:122-128.

5) Healing of an arterial leg ulcer by compression bandaging: a case report. Sanchez C, Partsch H. J Wound Care WUWHS Supplement 2017;26(2): S18-22.

6) Chronic Venous Insufficiency: A Frequently Underdiagnosed and Undertreated Pathology.
 Spiridon M, Corduneanu D. MAEDICA – a Journal of Clinical Medicine 2017; 12(1): 59-61.
 7) Role of physical therapists in the management of individuals at risk for or diagnosed with

venous thromboembolism: Evidence-based clinical practice guideline. Hillegass E, Puthoff M, Frese EM, Thigpen M, Sobush DC, Auten B. Phys Ther. 2016; 96(2): 143-166. 8) Expert Consensus Document on Direct Ambulatory Venous Pressure Measurement. Reeder

SWI, Wolff O, Partsch H, et al. Int Angiology. 2013;32(5):453-458. 3)3